



Summary Feedback

(Combined feedback broadcasted at multiple times during last 2 weeks)

PRE - RECORDED ST1-ST4 Teaching Programme 2024

MSK - MRI for FRCR 2B

(a) How to report spine Part I (b) Exam cases viva (23rd, 24th, 30th & 31st March 2024)

Lecturer: Sajid Butt

Summary Points:

- Total Attendees: 407 from 37 Countries (Algeria, Afghanistan, Australia, Bangladesh, Bhutan, China, Egypt, Ghana, Hong Kong, India, Indonesia, Iraq, Ireland, Jordan, Kenya, Kuwait, Malaysia, Myanmar, Nepal, Nigeria, Norway, Oman, Pakistan, Poland, Qatar, Romania, Saudi Arabia, Singapore, South Africa, Sri Lanka, Swaziland, Türkiye, UAE, UK, Yemen, Zambia, Zimbabwe).
- Total duration: 3 hours (each session broadcasted multiple times)
- Total feedback received from 114 participants, from three different broadcasts



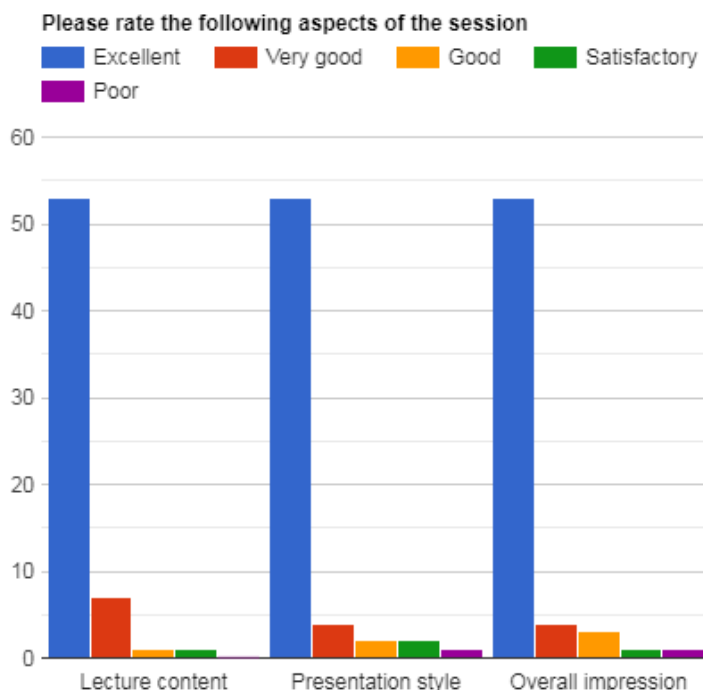

Did you find it useful
62 responses



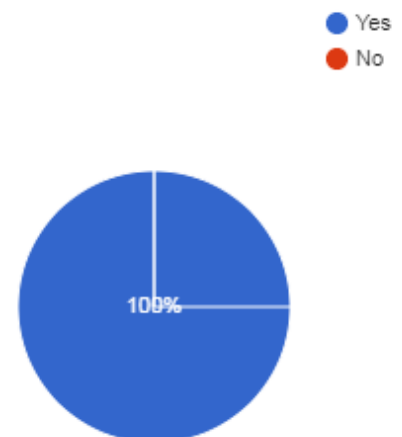

MSK - MRI for FRCR 2B (a) How to report spine Part I (b) Exam cases viva



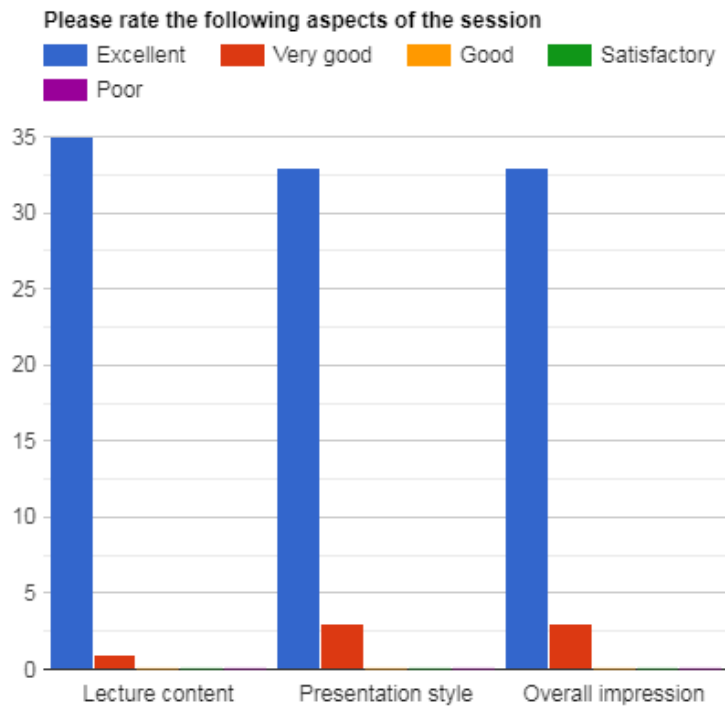

Did you find it useful
36 responses



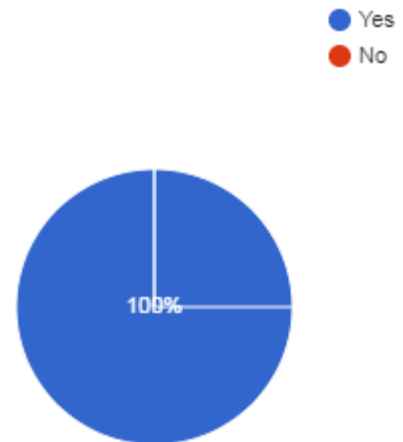

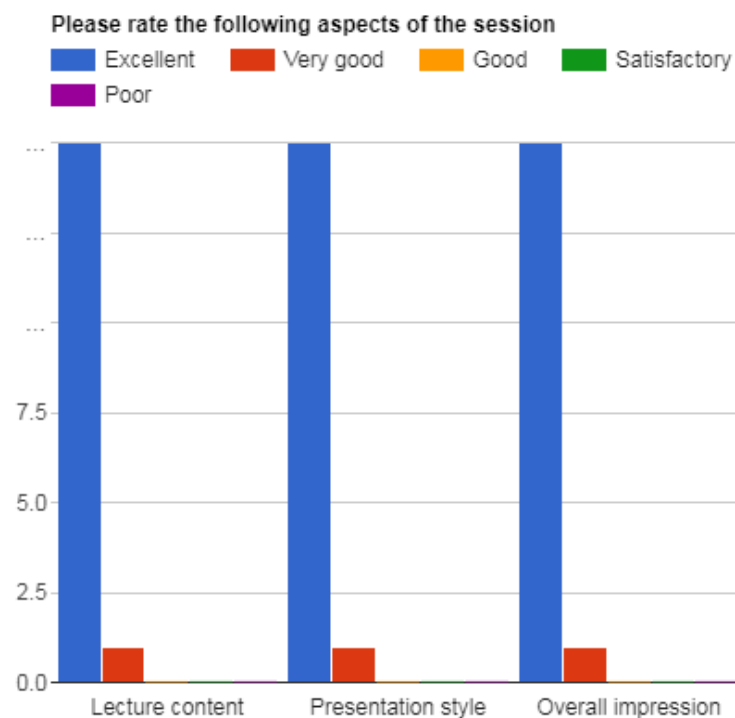

Did you find it useful
16 responses



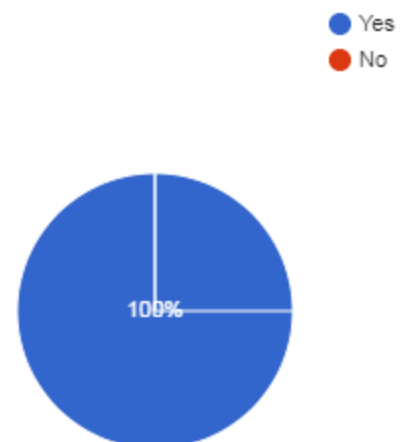

Testimonials

- Good anatomy revision session. Learnt a lot including new aspects never knew or understood before. Thanks (UK).
- Awesome lecture series with a very thorough in depth discussion on this commonly reported pathology/assessment of the MRI lumbar spine. Much appreciated. Thank you! (Malaysia).
- Great! informative and with full of teaching stuff (UAE).
- Excellent lecture, very useful practical tips for routine practice and exams (India).

MSK - MRI for FRCR 2B (a) How to report spine Part I (b) Exam cases viva

- Great teaching session. Very useful (Malaysia).
- All parts of the presentation were informative and educative (Algeria).
- Spine imaging information especially MRIs were very helpful both for the exam and daily reporting (Hong Kong).
- Excellent presentation (Qatar).
- Great lecture presentation (Saudi Arabia).
- I liked the following aspects the most; Radiological anatomy of spine & How to identify pars fracture in MR and importance of gadolinium (UK).
- Overall, it's good to let us know how to report an MRI spine (Malaysia).
- Most basic things about spinal imaging were covered (India).
- Excellent. Keep it up (Pakistan).
- Excellent. Thank you so much (Jordan).
- Great teaching session (Nigeria).
- Nice lecture (Bhutan).
- Very educative (Nigeria).
- Excellent as always (UK).
- Great teaching session. Thank you (Malaysia).
- Excellent teaching session (Algeria).
- All aspects were useful, from anatomy to reporting (UAE).
- Teaching and specialist insight/experience were the most useful (UK).
- Excellent explanations (UK).
- Way of teaching was the best (Pakistan).
- Excellent explanation of spinal MRI with good exam cases (Pakistan).
- Identifying iliolumbar ligament Pars Fracture was the best aspect (Pakistan).
- Very informative and easily understandable (Sri Lanka).
- The following were the aspects I found the most useful; Spine anatomy, MRI sequences, LSTV, Bertolotti syndrome and iliolumbar spine (Pakistan).
- Much needed because its everyday radiology (Saudi Arabia).
- Every single word was useful (Pakistan).
- Well organised (Qatar).
- Very informative (Pakistan).
- Excellent! (Malaysia).
- Excellent learning session (India).
- Great knowledge (Pakistan).
- Perfect (Pakistan).
- Concise points (Pakistan).
- I liked the basics of the whole spine and the additional information (South Africa).
- Detailed explanation from A to Z (Pakistan).
- Case description and candidates feedback is very valuable (Sri Lanka).
- All aspects covered were useful (Pakistan).
- Well done! (Pakistan).
- Superb (Pakistan).
- Excellent effort (Pakistan).
- Detailed explanation and interactive session (Pakistan).
- Excellent session (Saudi Arabia).

MSK - MRI for FRCR 2B (a) How to report spine Part I (b) Exam cases viva

- Teaching method and materials were the most useful (UAE).
- Detailed explanation (India).
- Every aspect was useful (India).
- Exposed a lot (UK).
- Excellent session (Pakistan).
- Superb (Pakistan).
- Great knowledge (Pakistan).
- It was perfect (UAE).
- Excellent style of presentation (Pakistan).
- Content and delivery were the best (UK).
- It was perfect (UAE).
- Detailed explanation, applied points and tips for practice (Egypt).
- Mistakes in my reporting were discussed (India).
- Excellent details (Pakistan).
- Excellent teaching session (Iraq).
- Back to basics is always a must! (Malaysia).
- All aspects are excellent (Pakistan).
- Teaching style and MRI cases were excellent (Pakistan).
- Excellent explanation (Sri Lanka).



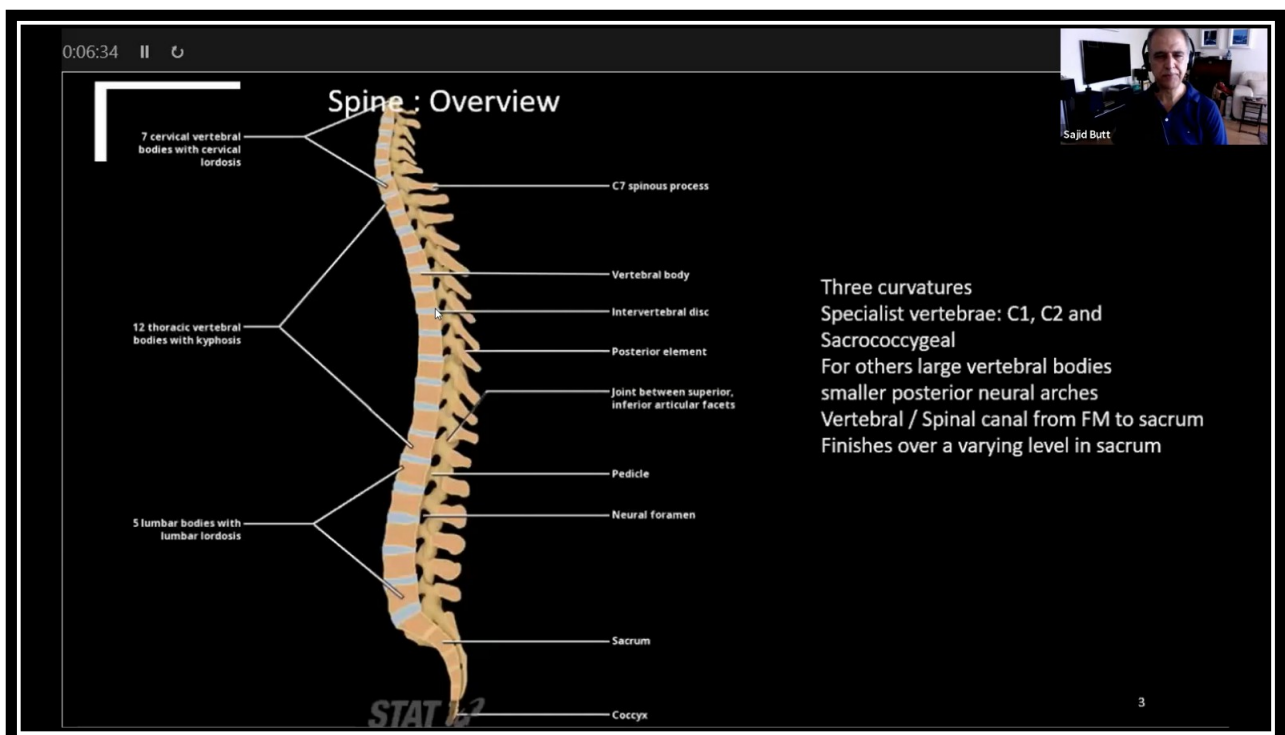

MSK - MRI for FRCR 2B (a) How to report spine Part I (b) Exam cases viva



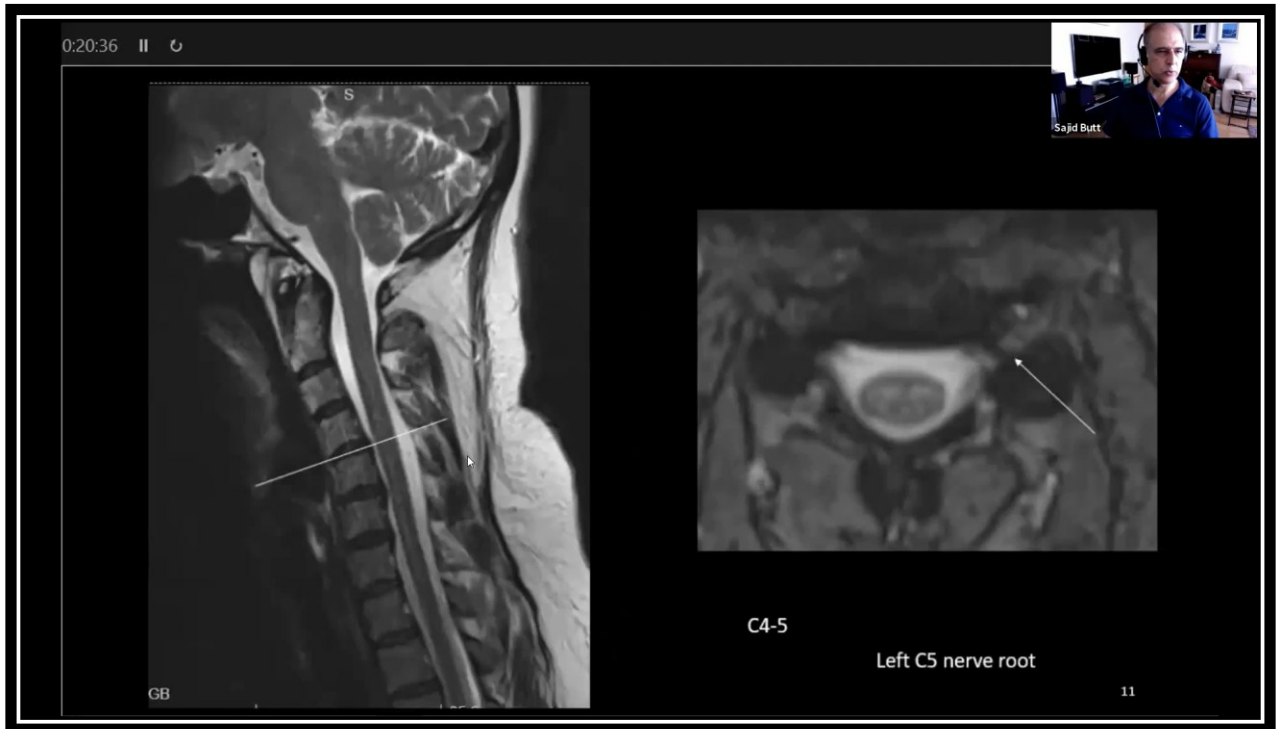

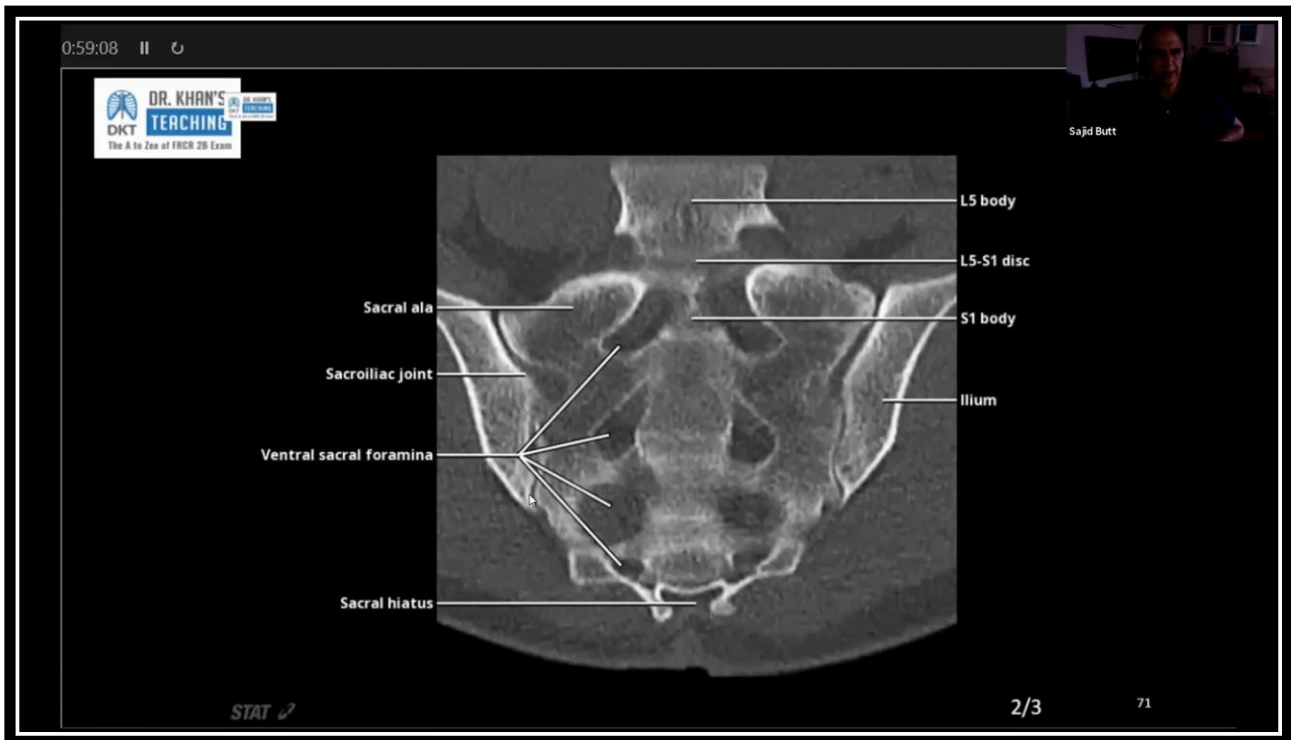

=====XX=====XX=====